RESEARCH LETTERS

Zika preventive measures. Using mosquito repellent was mentioned most frequently, more so than other available options, such as postponing travel to areas with local Zika activity or wearing long-sleeved shirts or pants. This finding makes sense because half of all preventive measure posts originate with commercial accounts, which often are promoting mosquito repellents. In addition, using mosquito repellent is not a complex behavior, and few barriers to its use likely exist beyond mild inconvenience. However, when a Zika vaccine becomes available, the conversation about Zika preventive measures on Instagram will likely change because vaccination is not without controversy. Finally, cues to action were present in only 10.2% of the sample, and cues to self-efficacy were present in only 9.6% of the sample. Public health communications professionals should focus on increasing these forms of messaging on social media, especially when a vaccine becomes available.

Overall, the Zika-focused posts in this sample reflected a high level of perceived threat and a low level of expressed self-efficacy. At least some of the responses seem to be maladaptive in nature. To counter this trend, public health organizations should consider increasing their activity regarding Zika prevention on Instagram. For example, they could emphasize the benefits and relative ease of restricting travel to high-risk areas, using repellent, and wearing protective clothing—and that the benefits of such actions outweigh the barriers. Because the salience of Zika tends to wane after the summer, cues to action are particularly needed to remind the public of ongoing risk, especially travel-related risk. Last, once a vaccine becomes available, it will be essential to promote the safety and efficacy of the vaccine and counter misinformation about vaccination side effects more generally.

About the Author

Dr. Guidry is an assistant professor at the Richard T. Robertson School of Media and Culture at Virginia Commonwealth University, Richmond, VA. Her research interests are information and message testing using visual social media platforms, as well as designing and evaluating health promotion campaigns using health behavior theoretical models.

References

- Lipkus IM. Numeric, verbal, and visual formats of conveying health risks: suggested best practices and future recommendations. Med Decis Making. 2007;27:696–713. http://dx.doi.org/10.1177/ 0272989X07307271
- Lee ST, Basnyat I. From press release to news: mapping the framing of the 2009 H1N1 A influenza pandemic. Health Commun. 2013;28:119–32. http://dx.doi.org/10.1080/10410236.2012.658550
- Houts PS, Doak CC, Doak LG, Loscalzo MJ. The role of pictures in improving health communication: a review of research on attention, comprehension, recall, and adherence. Patient Educ Couns. 2006;61:173–90. http://dx.doi.org/10.1016/ j.pec.2005.05.004

- Smith A. Social media use in 2018 [cited 2018 Aug 8]. http://www.pewinternet.org/2018/03/01/social-media-use-in-2018/
- Fung IC-H, Blankenship EB, Goff ME, Mullican LA, Chan KC, Saroha N, et al. Zika-virus-related photo sharing on Pinterest and Instagram. Disaster Med Public Health Prep. 2017;11:656–9. http://dx.doi.org/10.1017/dmp.2017.23
- Seltzer EK, Horst-Martz E, Lu M, Merchant RM. Public sentiment and discourse about Zika virus on Instagram. Public Health. 2017; 150:170–5. http://dx.doi.org/10.1016/j.puhe.2017.07.015
- Glanz K, Rimer BK, Lewis ML. Health behavior and health education: theory, research, and practice. San Francisco: Jossey-Bass; 2008.
- Janz NK, Becker MH. The Health Belief Model: a decade later. Health Educ Q. 1984;11:1–47. http://dx.doi.org/10.1177/ 109019818401100101
- Witte K. Putting the fear back into fear appeals: The extended parallel process model. Communications Monograph. 1992;59:329–49. http://dx.doi.org/10.1080/03637759209376276

Address for correspondence: Jeanine P.D. Guidry, Robertson School of Media and Culture, Virginia Commonwealth University, 901 W Main St, Rm 2216, Richmond, VA 23284, USA; email: guidryjd@vcu.edu

Zoonotic Endocarditis in a Man, the Netherlands

Janneke Sleutjens, Dennie Meijer, Paola G. Meregalli, Leendert Bakker, Jaap A. Wagenaar, Birgitta Duim, Aldert Zomer

Author affiliations: Utrecht University, Utrecht, the Netherlands (J. Sleutjens, J.A. Wagenaar, B. Duim, A. Zomer); Academical Medical Centre, Amsterdam, the Netherlands (D. Meijer, P.G. Meregalli); Tergooi Hospital, Hilversum, the Netherlands (L. Bakker); Wageningen Bioveterinary Research, Lelystad, the Netherlands (J.A. Wagenaar)

DOI: https://doi.org/10.3201/eid2501.181029

In 2017, endocarditis caused by *Streptococcus equi* subspecies *zooepidemicus* was diagnosed in a man in the Netherlands who had daily contact with horses. Whole-genome sequencing of isolates from the man and his horses confirmed the same clone, indicating horse-to-human transmission. Systematic reporting of all zoonotic cases would help with risk assessment.

On July 23, 2017, a 62-year-old man sought care at the emergency department of Tergooi Hospital (Hilversum, the Netherlands) for general malaise and fever up to

40.6°C (105.1°F). Nine months earlier, the patient's aortic valve had been replaced with a mechanical prosthesis. The emergency department staff found no cause for his complaints. Blood test results suggested an active infection; C-reactive protein concentration was 250 mg/L (reference value <10 mg/L). Blood culture grew gram-positive cocci, which were identified by matrix-assisted laser desorption/ionization time-of-flight mass spectrometry (Microflex LT; Bruker, http://www.bruker.com) as Streptococcus equi subspecies zooepidemicus. The MIC for penicillin was 0.016 and for gentamicin was 16 mg/L.

Cardiac ultrasonography revealed a small, mobile structure adhering to the aortic valve prosthesis, at the side of the left ventricle outflow tract, which was possibly bacterial vegetation. An abscess was present in the aortic root at the side of the left coronary artery. The diagnosis was bacterial endocarditis of the prosthetic valve caused by *S. equi* subsp. *zooepidemicus*.

The patient received high doses of penicillin (2 million IU/4 h for 6 wk) and gentamicin (3 mg/kg/24 h for 2 wk) intravenously, according to national guidelines (https://www.swab.nl/richtlijnen). Results of subsequent blood cultures taken on days 4 and 8 after admission were negative, and the patient was discharged after 6 weeks of treatment.

Several case reports have described the potential for S. equi subsp. zooepidemicus to cause severe infection in humans. Contact with horses is a possible source of infection (1-5). The patient we describe had frequent contact with 7 horses stabled in his yard. Two weeks before his hospital admission, horse A showed signs of an upper airway infection: copious bilateral purulent nasal discharge, coughing, and fever up to 39.1°C (102.4°F; reference range 37.5°C-38.3°C [99.5°F-100.9°F]). Seventeen days later, horse B showed similar signs. After a nasal swab sample from horse B tested by the Animal Health Service (Deventer, the Netherlands) had a negative PCR result for S. equi subsp. equi, we collected nasal swab samples from all 7 horses and cultured them for streptococci on blood agar (Oxoid, http://www.oxoid.com) at 37°C for 48 h. Culture results were positive for S. equi subsp. zooepidemicus for 4 of the 7 horses. Horses A and B recovered uneventfully without antimicrobial drug treatment.

To investigate the relatedness of isolates, we fully sequenced 2 isolates from horse A, 4 isolates from horse B, 2 isolates from horse C, 1 isolate from horse D, and 1 isolate from the human patient. We identified sequence type (ST) 212 in 1 isolate from horse A, all 4 isolates from horse B, the 2 isolates from horse C, and the isolate from the patient (Appendix Table, https://wwwnc.cdc.gov/EID/article/25/1/18-1029-App1.pdf). All genomes were aligned with a selection of publicly available *S. equi* subsp.

zooepidemicus isolates. We constructed a core-genome alignment of 1.55 Mb, representing 76% of the genome of the reference isolate MGCS10565. Comparison of the S. equi subsp. zooepidemicus core genomes showed that the human and animal ST212 isolates had 100% identical core genomes (Appendix Figure), strongly suggesting that the same clone was present in the human patient and the animals. Construction of core-genome alignments of the ST212 isolates resulted in a 1.94-Mb core genome, 97% of the genome of the ST212 isolates; only 3% of the genome was located in the accessory genome. We extracted single-nucleotide polymorphisms (SNPs) that differed between these isolates and used them to generate a minimalspanning tree (Figure). The number of SNPs between the human and horse isolates did not differ significantly from the number of SNPs differing between horse isolates, thereby demonstrating animal-to-human transmission of S. equi subsp. zooepidemicus.

In healthy horses, S. equi subsp. zooepidemicus is a commensal organism of the upper respiratory and lower genital tracts and can cause secondary infections (6). However, in 2010, a large outbreak in Iceland showed that S. equi subsp. zooepidemicus might be a primary pathogen that spreads clinically among horses without any other predisposing factors (7). Infections with S. equi subsp. zooepidemicus in humans, especially confirmed cases originating from contact with horses, are rare. Only a few reports confirm a horse as the source of infection by whole-genome sequencing (7,8). Systematic reporting of suspected or confirmed transmission of pathogens between horses and humans is lacking. Such reporting would support the estimation of the burden of equine-origin zoonotic infections in humans, which is needed as the equine industry continues to grow. Collaboration among disciplines to develop such a reporting system is fundamental for enabling reliable assessment of the potential risk for humans to become ill after contact with horses and the usefulness of implementing precautionary measures for patients with specific conditions.

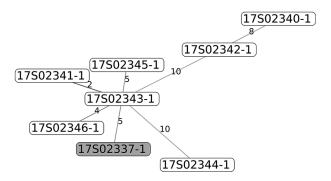

Figure. Minimal-spanning tree of 34 single-nucleotide polymorphisms. Gray indicates the human isolate. Single-nucleotide polymorphisms counts are given.

Acknowledgment

We thank Carolien Flemming for excellent support with diagnostic microbiology.

About the Author

Dr. Sleutjens is an equine ambulatory veterinarian. Her research interest is the effects of head and neck position on the welfare of the equine athlete.

References

- Eyre DW, Kenkre JS, Bowler ICJW, McBride SJ. Streptococcus equi subspecies zooepidemicus meningitis—a case report and review of the literature. Eur J Clin Microbiol Infect Dis. 2010;29:1459–63. http://dx.doi.org/10.1007/s10096-010-1037-5
- Minces LR, Brown PJ, Veldkamp PJ. Human meningitis from Streptococcus equi subsp. zooepidemicus acquired as zoonoses. Epidemiol Infect. 2011;139:406–10. http://dx.doi.org/10.1017/ S0950268810001184
- Altreuther M, Lange C, Myhre HO, Hannula R. Aortic graft infection and mycotic aneurysm with *Streptococcus equi* zooepidemicus: two cases with favorable outcome of antibiotic treatment. Vascular. 2013;21:6–9. http://dx.doi.org/10.1258/ vasc.2011.cr0299
- van Samkar A, Brouwer MC, van der Ende A, van de Beek D. *Streptococcus equi* meningitis. Clin Microbiol Infect. 2016;22:e3– 4. http://dx.doi.org/10.1016/j.cmi.2015.09.003
- Kittang BR, Pettersen VK, Oppegaard O, Skutlaberg DH, Dale H, Wiker HG, et al. Zoonotic necrotizing myositis caused by Streptococcus equi subsp. zooepidemicus in a farmer. BMC Infect Dis. 2017;17:147. http://dx.doi.org/10.1186/s12879-017-2262-7
- Fulde M, Valentin-Weigand P. Epidemiology and pathogenicity of zoonotic streptococci. In: Chhatwal G, editor. Current Topics in Microbiology and Immunology. New York: Springer;2012. p. 49–81.
- Björnsdóttir S, Harris SR, Svansson V, Gunnarsson E, Sigurðardóttir ÓG, Gammeljord K, et al. Genomic dissection of an Icelandic epidemic of respiratory disease in horses and associated zoonotic cases. MBiol. 2017;8:e00826–17.
- Pelkonen S, Lindahl SB, Suomala P, Karhukorpi J, Vuorinen S, Koivula I, et al. Transmission of *Streptococcus equi* subspecies *zooepidemicus* infection from horses to humans. Emerg Infect Dis. 2013;19:1041–8. http://dx.doi.org/10.3201/eid1907.121365

Address for correspondence: Janneke Sleutjens, Utrecht University, Department of Equine Sciences, Faculty of Veterinary Medicine, Yalelaan 112, 3584 CM Utrecht, the Netherlands; email: j.sleutjens@uu.nl

Trachoma in 3 Amerindian Communities, Venezuelan Amazon, 2018

Oscar Noya-Alarcón, Maríapía Bevilacqua, Alfonso J. Rodríguez-Morales

Author affiliations: Universidad Central de Venezuela, Caracas, Venezuela (O. Noya-Alarcón); Asociación Venezolana para la Conservación de Áreas Naturales, Caracas (M. Bevilacqua); Universidad Tecnológica de Pereira, Pereira, Colombia (A.J. Rodríguez-Morales); Universidad Privada Franz Tamayo, Cochabamba, Bolivia (A.J. Rodríguez-Morales)

DOI: https://doi.org/10.3201/eid2501.181362

Trachoma is among the most common infectious causes of blindness. During January–May 2018, a total of 4 trachoma cases were diagnosed among Amerindians of the Yanomami ethnic group in 3 communities of southern Venezuela. This country has social and environmental conditions conducive to the endemicity of this neglected tropical disease.

Trachoma, caused by the bacterium *Chlamydia trachomatis*, is the most common infectious cause of blindness. It is endemic to many of the poorest and most remote areas of Africa, Asia, Australia, the Middle East, and Latin America (I). Trachoma causes visual impairment in \approx 2.2 million persons worldwide, of whom 1.2 million are completely blind (2). As of April 2018, \approx 158 million persons living in districts to which trachoma is endemic are at risk (3). In South America, trachoma is considered endemic to Brazil (4) and Colombia (5) but not to Venezuela. We describe 4 patients in whom trachoma was diagnosed during January–May 2018 in 3 communities in the Amazon region of southern Venezuela. All were Amerindians of the Yanomami ethnic group living near rivers in extensive, well-conserved international forest frontiers.

During January–May 2018, in the integrated healthcare system in the Venezuela states of Amazonas and Bolivar, 4 trachoma cases were detected. Two cases occurred in the Yanomami community of Kuyuwiniña, Alto Caura River basin, Bolivar, and 1 case occurred in each of 2 communities of the upper Orinoco River basin of Amazonas (Oroshi and Rashakami) (Appendix Figure 1, https://wwwnc.cdc.gov/EID/article/25/1/18-1362-App1.pdf).

Case-patient 1 was a 38-year-old woman from Oroshi with a 5-month history of trachomatous trichiasis (TT), pain, madarosis, blepharitis, and conjunctivitis in both eyes. Casepatient 2 was a 35-year-old woman from Kuyuwiniña with a 6-month history of TT, pain, madarosis, blepharitis, and conjunctivitis in both eyes; corneal opacity in the right eye; and full blindness in the left eye (Appendix Figure 2). Case-patient 3 was a 45-year-old man from Kuyuwiniña with a 5-year