## Polio-like Manifestation of Powassan Virus Infection with Anterior Horn Cell Involvement, Canada

## **Appendix**



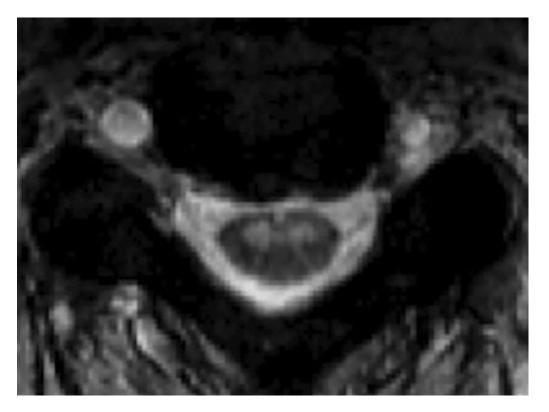

**Appendix Figure**. Axial T2-weighted image of cervical spinal cord in a patient with Powassan virus infection. A longitudinal hyperintensity of the anterior horn is visible from C3 to C6.