Notes from the Field

Rapidly Growing Nontuberculous *Mycobacterium* Wound Infections Among Medical Tourists Undergoing Cosmetic Surgeries in the Dominican Republic — Multiple States, March 2013–February 2014

David Schnabel, MD¹, Joanna Gaines, PhD², Duc B. Nguyen, MD³, Douglas H. Esposito, MD², Alison Ridpath, MD⁴, Kari Yacisin, MD⁴, Jose A. Poy, MD⁴, Jocelyn Mullins, DVM⁵, Rachel Burns, MPH⁶, Virginia Lijewski, MPH⁶, Nora P. McElroy, MPH⁶, Nina Ahmad, MD⁷, Cassandra Harrison, MSPH⁸, Ellen J. Parinelli, MPH⁹, Amanda L. Beaudoin, DVM¹⁰, Leah Posivak-Khouly, MPH¹¹, P. Scott Pritchard, MPH¹², Bette J. Jensen, MMSc³, Nadege C. Toney, MS³, Heather A. Moulton-Meissner, PhD³, Edith N. Nyangoma, MD², M. Anita Barry, MD¹³, Katherine A. Feldman, DVM¹, David Blythe, MD¹, Joseph F. Perz, DrPH³, Oliver W. Morgan, PhD¹⁴, Phyllis Kozarsky, MD², Gary W. Brunette, MD², Mark Sotir, PhD² (Author affiliations at end of text)

In August 2013, the Maryland Department of Health and Mental Hygiene (MDHMH) was notified of two persons with rapidly growing nontuberculous mycobacterial (RG-NTM) surgical-site infections. Both patients had undergone surgical procedures as medical tourists at the same private surgical clinic (clinic A) in the Dominican Republic the previous month. Within 7 days of returning to the United States, both sought care for symptoms that included surgical wound abscesses, clear fluid drainage, pain, and fever. Initial antibiotic therapy was ineffective. Material collected from both patients' wounds grew *Mycobacterium abscessus* exhibiting a high degree of antibiotic resistance characteristic of this organism (1).

Attempting to identify additional cases, MDHMH posted Epi-X* alerts in August, November, and December 2013. Health department officials in Connecticut, Florida, Massachusetts, New Jersey, New York, Pennsylvania, Boston, and New York City, and CDC officials joined MDHMH to investigate possible cases reported. Official health alerts from state and local health departments and notifications through the Emerging Infections Network and the American Society of Plastic Surgeons requested that health-care providers and the public health community report additional patients. A probable case was defined as a soft-tissue infection unresponsive to standard antibiotic therapy in a patient who had undergone

cosmetic surgery in the Dominican Republic after March 1, 2013. A confirmed case was defined as a probable case testing positive for RG-NTM. Patients with probable and confirmed infection were interviewed by using a standardized questionnaire; a systematic abstraction of patients' medical records is ongoing. Pulsed-field gel electrophoresis of available isolates from patients associated with clinic A is being performed at CDC and the New York City Department of Health and Mental Hygiene.

As of February 21, 2014, a total of 19 cases were identified from five states (New York, 11; Massachusetts, three; Connecticut, two; Maryland, two; and Pennsylvania, one). Sixteen (84%) cases were confirmed, and three (16%) were probable. All patients are female (aged 18-59 years). Twelve (63%) reported undergoing surgery at clinic A, and seven (37%) reported surgery at seven other Dominican Republic surgical clinics. The most common cosmetic surgical procedures were liposuction (74%), abdominoplasty (58%), and breast implantation (32%); all procedures occurred during March-November 2013 (Figure), and illness onsets occurred during April–November 2013. Fourteen (74%) were hospitalized in the United States and required multiple therapeutic and corrective surgical procedures and long courses of antibiotics; five were treated as outpatients. No deaths were reported. Of the 16 confirmed cases, 13 (81%) were Mycobacterium abscessus infections; two (12%) were M. fortuitum infections; and one (6%) is pending final speciation. Of the 18 patients who were interviewed, 13 (72%) were born in the Dominican Republic.

CDC notified Dominican public health authorities of the outbreak investigation and recommended patient follow-up and onsite assessment of infection control practices at the implicated clinics. Clinic A has been closed temporarily by Dominican authorities. This and other outbreaks underscore the risk for infection, including RG-NTM infection, resulting from medical tourism (2,3). CDC advises all persons planning to receive surgical care outside the United States to verify that the health-care provider and facility they are considering using are licensed and accredited by an internationally recognized accreditation organization before proceeding (4,5). These findings indicate that health-care providers consider RG-NTM among patients with a history of cosmetic surgery in the Dominican Republic who also have a surgical-site infection that fails to respond to standard therapy.

^{*} Epi-X is a CDC-operated, web-based information exchange for public health practitioners. Additional information available at http://www.cdc.gov/epix.

FIGURE. Number of U.S. patients (N = 19) with rapidly growing nontuberculous *Mycobacterium* infections associated with cosmetic surgery in the Dominican Republic, by week of procedure — March 2013–February 2014

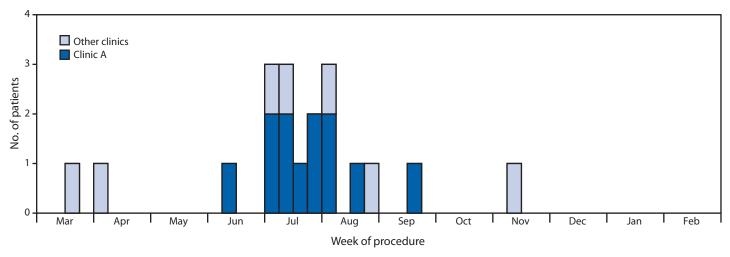

Acknowledgments

Alice M. Shumate, PhD, New Jersey Department of Health. Althea Hayden, MD, University of British Columbia. Alice Tyler, University College London. Yahaira Gerardo, Boston Public Health Commission. Susan M. Rhee, MD, Division of Infectious Diseases, Johns Hopkins Bayview Medical Center. Adena H. Greenbaum, MD, Division of Infectious Diseases, Johns Hopkins Hospital. Lucy E. Wilson, MD, Jafar H. Razeq, PhD, Maryland Department of Health and Mental Hygiene. Jack Ross, MD, Hartford Hospital. Philip Kurpiel, PhD, New York State Metropolitan Area Regional Office. Vincent E Escuyer, PhD, Wadsworth Center. Marina Keller, MD, Orange Regional Medical Center.

References

- 1. Nessar R, Cambau E, Reyrat JM, Murray A, Gicquel B. *Mycobacterium abscessus*: a new antibiotic nightmare. J Antimicrob Chemother 2012;67:810–8.
- CDC. Brief report: Nontuberculous mycobacterial infections after cosmetic surgery—Santo Domingo, Dominican Republic, 2003–2004. MMWR 2004;53:509.
- Furuya EY, Paez A, Srinivasan A, et al. Outbreak of Mycobacterium abscessus
 wound infections among "lipotourists" from the United States who
 underwent abdominoplasty in the Dominican Republic. Clin Infect Dis
 2008;46:1181–8.
- 4. Lee CV, Balaban V. The pre-travel consultation, counseling, and advice for travelers [chapter]: medical tourism. In: Brunette GW, ed. CDC health information for international travel 2014. New York, NY: Oxford University Press; 2014:127–31. Available at http://wwwnc.cdc.gov/travel/ yellowbook/2014/chapter-2-the-pre-travel-consultation/medical-tourism.
- Chen LH, Wilson ME. The globalization of healthcare: implications of medical tourism for the infectious disease clinician. Clin Infect Dis 2013;57:1752–9.

¹Maryland Department of Health and Mental Hygiene, ²Division for Global Migration and Quarantine, National Center for Emerging and Zoonotic Infectious Diseases, CDC; ³Division of Healthcare Quality and Promotion, National Center for Emerging and Zoonotic Infectious Diseases, CDC; ⁴New York City Department of Health and Mental Hygiene, New York, New York; ⁵Connecticut Department of Public Health; ⁶Massachusetts Department of Public Health; ⁷New York State Department of Health; ⁸New York State Metropolitan Area Regional Office; ⁹New York State Orange County Health Department; ¹⁰Pennsylvania Department of Health; ¹¹Montgomery County Health Department, Norristown, Pennsylvania; ¹²Florida Department of Health; ¹³Boston Public Health Commission, Boston, Massachusetts; ¹⁴Dominican Republic Country Office, Center for Global Health, CDC (Corresponding author: David Schnabel, dschnabel@cdc.gov, 410-767-7395)