### References

- Butler T. Plague gives surprises in the first decade of the 21st century in the United States and worldwide. Am J Trop Med Hyg. 2013;89:788–93. http://dx.doi.org/10.4269/ajtmh.13-0191
- Zhou D, Han Y, Yang R. Molecular and physiological insights into plague transmission, virulence and etiology. Microbes Infect. 2006;8:273–84. http://dx.doi.org/10.1016/j.micinf.2005.06.006
- 3. Pollitzer R. Plague. Geneva: World Health Organization; 1954.
- Wendte JM, Ponnusamy D, Reiber D, Blair JL, Clinkenbeard KD. In vitro efficacy of antibiotics commonly used to treat human plague against intracellular *Yersinia pestis*. Antimicrob Agents Chemother. 2011;55:3752–7. http://dx.doi.org/10.1128/AAC.01481-10
- Raoult D, Mouffok N, Bitam I, Piarroux R, Drancourt M. Plague: history and contemporary analysis. J Infect. 2013;66: 18–26. http://dx.doi.org/10.1016/j.jinf.2012.09.010
- Mwengee W, Butler T, Mgema S, Mhina G, Almasi Y, Bradley C, et al. Treatment of plague with gentamicin or doxycycline in a randomized clinical trial in Tanzania. Clin Infect Dis. 2006;42:614–21. http://dx.doi.org/10.1086/500137
- US Food and Drug Administration. sNDA approval-animal efficacy: ciprofloxacin [cited 2016 Jun 13]. http://www.accessdata. fda.gov/drugsatfda\_docs/appletter/2015/019537Orig1s083,019847 Orig1s055,019857Orig1s063,020780Orig1s041ltr.pdf
- National Institute of Allergy and Infectious Diseases. Treatment of pneumonic plague: medical utility of ciprofloxacin [cited 2016 Jun 13]. http://www.fda.gov/downloads/AdvisoryCommittees/ CommitteesMeetingMaterials/Drugs/Anti-InfectiveDrugsAdvisory-Committee/UCM297865.pdf
- 9. Chu MC. Laboratory manual of plague diagnostic tests. Washington: US Department of Health and Human Services; 2000.
- Hooper D, Strahilevitz J. Quinolones. In: Bennett J, Dolin R, Blaser M, editors. Principles and practice of infectious diseases. 8th ed. Vol. 1. New York: Elsevier; 2015. p. 419–39.

Author for correspondence: Paul Mead, Centers for Disease Control and Prevention, 3156 Rampart Rd, Fort Collins, CO 80521, USA; email: pmead@cdc.gov

# Mycobacterium tuberculosis Infection in Free-Roaming Wild Asian Elephant

Basavegowdanadoddi Marinaik Chandranaik, Beechagondahalli Papanna Shivashankar, Kunigal Srinivasa Umashankar, Poojappa Nandini, Papanna Giridhar, Somenahalli Munivenkatappa Byregowda, Basavegowdanadoddi Marinaik Shrinivasa

DOI: http://dx.doi.org/10.3201/eid2303.161439

Author affiliations: Institute of Animal Health and Veterinary Biologicals, Hebbal, Bangalore, India (B.M. Chandranaik, B.P.Shivashankar, P.Nandini, P.Giridhar, S.M.Byregowda); Rajiv Gandhi National Park, Mysore District, Karnataka, India (K.S.Umashankar); National Institute for Research in Tuberculosis, Chennai, India (B.M.Shrinivasa)

Postmortem examination of a wild Asian elephant at Rajiv Gandhi National Park, India, revealed nodular lesions, granulomas with central caseation, and acid-fast bacilli in the lungs. PCR and nucleotide sequencing confirmed the presence of *Mycobacterium tuberculosis*. This study indicates that wild elephants can harbor *M. tuberculosis* that can become fatal.

Tuberculosis (TB), a pandemic, highly contagious disease caused by *Mycobacterium tuberculosis* complex, has affected up to one third of the world's human population. The South-East Asia Region (SEAR), which contains nearly one fourth of the world population, alone accounts for 38% of illnesses and 39% deaths caused by TB worldwide. India accounts for 58% of all forms of TB in SEAR and 55.6% of deaths caused by TB (excluding those among HIV-positive persons) in SEAR (1).

*M. bovis* is widespread in domestic animals and has been extensively documented in both captive and freeranging wildlife. Although *M. tuberculosis* is primarily a pathogen of humans (2), it has been reported in zoo species (3,4) as well as in a formerly captive elephant in Africa (5) and a free-roaming elephant in Sri Lanka (6). We report the pathology and molecular characterization of *M. tuberculosis* in a wild Asian elephant (*Elephas maximus*) that had no known history of human contact and present implications for wildlife health.

In February 2016, a carcass of an  $\approx 65$ -year-old freeroaming wild Asian elephant was found in the forest of Rajiv Gandhi National Park (RGNP), Karnataka, India. On postmortem examination, the lungs showed widely disseminated white-yellowish firm nodules with central caseous necrosis, distributed throughout the parenchyma (Figure, panel A). The bronchial and mediastinal lymph nodes were enlarged with nodular areas of caseous necrosis and calcification. Impression smears from the cut surfaces of lungs on staining by Ziehl-Neelsen method showed bundles of pink-stained acid-fast organisms.

DNA extracted from the lung tissue were subjected to PCR targeting amplification of a conserved region on *M. tuberculosis* complex by using forward primer 5'-GAC-CACGACCGAAGAATCCGCTG-3' and reverse primer 5'-CGGACAGGCCGAGTTTGGTCATC-3' (7), which yielded a specific amplicon of 445 bp, indicating presence of a pathogenic mycobacterium. To detect *M. bovis*, we used forward primer 5'-CACCCCGATGATCTTCTGTT-3' and reverse primer 5'-GCCAGTTTGCATTGCTATT-3 'to amplify an 823-bp region on a 12.7-kb fragment of *M. bovis*. To detect *M. tuberculosis*, we used forward primer

### RESEARCH LETTERS

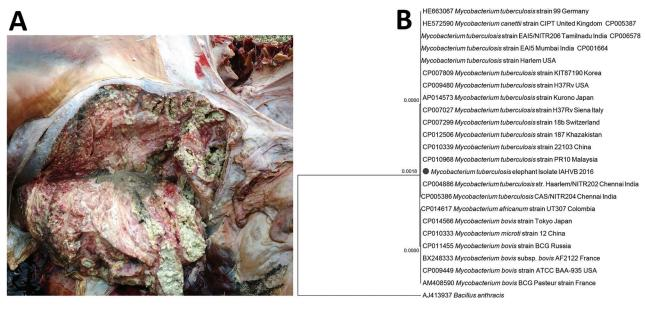

0.25 0.20 0.15 0.10 0.05 0.00 Relative times

Figure. Findings from a deceased wild free-roaming Asian elephant (*Elephas maximus*) infected with *Mycobacterium tuberculosis*, Rajiv Gandhi National Park, Karnataka, India, 2016. A) Results of postmortem examination of the lungs. Note the widely disseminated firm nodules with central caseous necrosis. B) Phylogenetic analysis.

5'-CACCCCGATGATCTTCTGTT-3' and reverse primer 5'-GACCCGCTGATCAAAGGTAT-3' to amplify a 389-bp region on a 12.7-kb fragment of *M. tuberculosis* (7). The PCR used to detect *M. bovis* did not yield amplifications. PCR used to detect *M. tuberculosis* yielded a specific amplicon of 389 bp, indicating the presence of *M. tuberculosis* in the lung tissue.

Nucleotide sequencing of the obtained 389-bp amplicon and subsequent phylogenetic analysis using MEGA6 software (8) showed 100% nt sequence identity with *M. tuberculosis* isolates deposited in GenBank (Figure, panel B), confirming the pathogen as *M. tuberculosis*. The distance map indicated that the isolate was of Indian origin. Lung samples processed and subjected for histopathologic examination in accordance with standard protocols (9) showed multiple granulomas, each with central caseum, surrounded by inflammatory cells and a fibrous capsule.

The gross pathology, histopathology, PCR detection, and phylogenetic analysis confirmed the infection as TB caused by the human pathogen *M. tuberculosis*. However, the uniqueness of this investigation is that this elephant had no known history of contact with humans, making the source of infection difficult to determine. Because ecologic, environmental, and demographic factors influence the emergence of disease (10), the infection in this elephant could be attributable to one of the following reasons. Although RGNP is an uninhabited forest, eco-tourist activities give tourists limited access to wildlife areas. Furthermore, a highway connecting 2 states, Karnataka and Kerala, passes through RGNP, enabling transit of large numbers of human through the forest. A possibility also exists that wild elephants could accidentally enter villages adjoining the forest areas in search of feed and water.

Although remote possibilities, these events can create opportunities for susceptible wildlife populations to be exposed to human pathogens. If the elephant was not infected by accidental human contacts, then it must have acquired the disease in the wild, which leads to a larger question: can wildlife species maintain and spread *M. tuberculosis* to other susceptible species in the wild?. Comprehensive studies are needed to assess the status of TB among wild animals and to examine whether wildlife can be a potential reservoir of the disease. Irrespective of source of the infection, our study indicates that elephants living in the wild can harbor *M. tuberculosis*, which can become clinical and fatal.

Dr. Chandranaik is a veterinarian working as a scientist at the Research and Disease Investigation Division of the Institute of Animal Health and Veterinary Biologicals. His research interests include the molecular epidemiology of zoonotic pathogens.

#### References

 World Health Organization, Regional Office for South-East Asia. Tuberculosis control in the South-East Asia Region: annual report, 2015 [cited 2016 Jul 14]. http://www.searo.who.int/tb/annual-tbreport-2015.pdf

- Alexander KA, Pleydell E, Williams MC, Lane EP, Nyange JFC, MichelAL. *Mycobacterium tuberculosis*: an emerging disease of free-ranging wildlife. Emerg Infect Dis. 2002;8:598–601. http://dx.doi.org/10.3201/eid0806.010358
- Montali RJ, Mikota SK, Cheng LI. Mycobacterium tuberculosis in zoo and wildlife species. Rev Sci Tech. 2001;20:291–303. http://dx.doi.org/10.20506/rst.20.1.1268
- Oh P, Granich R, Scott J, Sun B, Joseph M, Stringfield C, et al. Human exposure following *Mycobacterium tuberculosis* infection of multiple animal species in a metropolitan zoo. Emerg Infect Dis. 2002;8:1290–3. http://dx.doi.org/10.3201/eid0811.020302
- Obanda V, Poghon J, Yongo M, Mulei I, Ngotho M, Waititu K, et al. First reported case of fatal tuberculosis in a wild African elephant with past human–wildlife contact. Epidemiol Infect. 2013;141:1476–80. http://dx.doi.org/10.1017/S0950268813000022
- Perera BVP, Salgadu MA, Gunawardena GSPS, Smith NH, Jinadasa HRN. First confirmed case of fatal tuberculosis in a wild Sri Lankan elephant.Gajah. 2014;41:28–31.
- Alex K, Verma R. PCR-SSCCP analysis in detecting point mutations targeting rpoB, katG and inhA genes for determining multi-drug resistance in *Mycobacterium bovis* and *Mycobacterium tuberculosis* strains. Indian J Anim Sci. 2014;84:1256–60.
- Tamura K, Stecher G, Peterson D, Filipski A, Kumar S. MEGA6: Molecular Evolutionary Genetics Analysis version 6.0. Mol Biol Evol. 2013;30:2725–9. http://dx.doi.org/10.1093/molbev/mst197
- Rishikesavan R, Chandranaik BM, Swathi B, Roopa S, Giridhar P, RenukaprasadC. Pathoepidemiological study of tuberculosis in *Panthera pardus*. Zoos Print J. 2010;25:28–9.
- Morse SS. Factors in the emergence of infectious diseases. Emerg Infect Dis. 1995;1:7–15. http://dx.doi.org/10.3201/eid0101.950102

Address for correspondence: Basavegowdanadoddi Marinaik Chandranaik, Scientist-2, Institute of Animal Health and Veterinary Biologicals, Bangalore 560 024, Karnataka, India; email: drbmchandranaik@gmail.com

# *Mycobacterium bovis* in a Free-Ranging Black Rhinoceros, Kruger National Park, South Africa, 2016

## Michele A. Miller,<sup>1</sup> Peter E. Buss,<sup>1</sup> Paul D. van Helden, Sven D.C. Parsons

Author affiliations: Stellenbosch University, Cape Town, South Africa (M.A. Miller, P.D. van Helden, S.D.C. Parsons); South African National Parks, Skukuza, South Africa (P.E. Buss)

DOI: http://dx.doi.org/10.3201/eid2303.161622

In 2016, an emaciated black rhinoceros (*Diceros bicor-nis*) was found in Kruger National Park, South Africa.

An interferon- $\gamma$  response was detected against mycobacterial antigens, and lung tissue was positive for *Mycobacterium bovis*. This case highlights the risk that tuberculosis presents to rhinoceros in *M. bovis*—endemic areas.

**B**lack rhinoceros (*Diceros bicornis*) are under severe threat from poaching and habitat loss. This species has been designated as critically endangered by the International Union for Conservation of Nature Red List (*I*). An estimated population of 5,000–5,445 animals are found in southern and eastern Africa, with just over 1,200 of those in South Africa (2). In Kruger National Park (KNP) in South Africa, the black rhinoceros population size is estimated at 400. KNP is considered an endemic area for *Mycobacterium bovis*, with cases reported in at least 12 wildlife species, including African buffalo, lion, kudu, and warthog (3).

Sporadic cases of tuberculosis (TB) caused by *M. tu-berculosis* or *M. bovis* have been reported in black rhinoceros housed in zoos or under semi-intensive management (4). Although *M. bovis* is present in livestock and other wildlife species in countries in Africa where rhinoceros populations are currently present, no cases of TB have been reported in free-ranging black rhinoceros.

On June 17, 2016, rangers in KNP reported a weak, emaciated, adult female black rhinoceros that had been stationary for 36 hours in the southern area of the park (25°7'16"S, 31°55'2"E). The discovery of this animal might have resulted from increased surveillance related to poaching. When veterinary staff arrived, the rhinoceros was unresponsive and recumbent and lifted its head only when darted. External injuries were not obvious. Because of its poor prognosis, the animal was euthanized after being immobilized. Postmortem evaluation revealed an emaciated animal (body condition score 1 out of 5, http:// www.daff.qld.gov.au/ data/assets/pdf file/0015/53520/ Animal-HD-Investigation-Condition-scores.pdf) with a subjectively heavy ectoparasite load. The subcutaneous and internal fat stores were reduced, consistent with the poor general body condition. Although teeth were worn, they appeared sufficient for mastication, and well-chewed ingesta was found in the gastrointestinal system. No grossly abnormal changes were found in the organs examined, except for the lungs and lymph nodes. On palpation of the lungs, numerous firm, focal, and irregular masses, 1-6 cm in diameter, were present in the right and left dorso-cranial two thirds of the lung lobes, with symmetric lesion distribution. On cut section, most lesions had a fibrous capsule and contained creamy necro-caseous material. Impression smears from the lung lesions revealed numerous acid-fast bacilli.

<sup>&</sup>lt;sup>1</sup>These authors contributed equally to this article.