SUPPLEMENTARY FIGURE 2. Progression of necrotic lesion on the back of a patient with severe monkeypox — United States, August 10–October 10, 2022

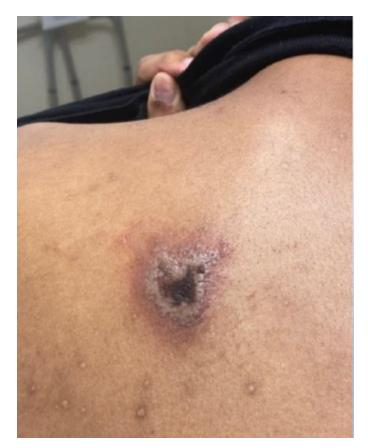

At initial evaluation

Photos by Alexandra Dretler, MD \*Patient has consented to the publication of these photographs.

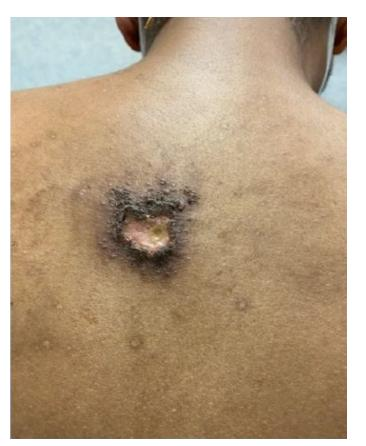

After 13 days of tecovirimat treatment

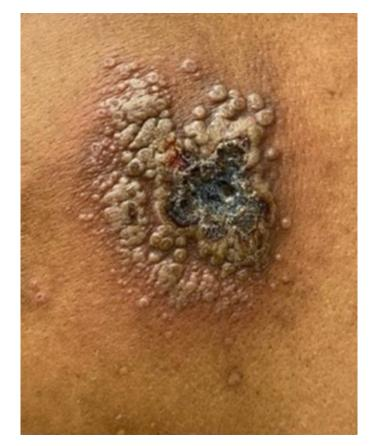

Second hospital admission