Fig. S5

A



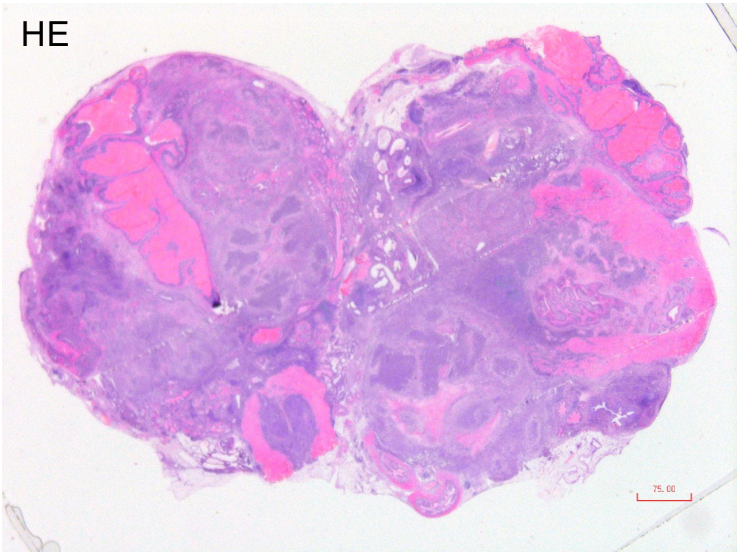

B

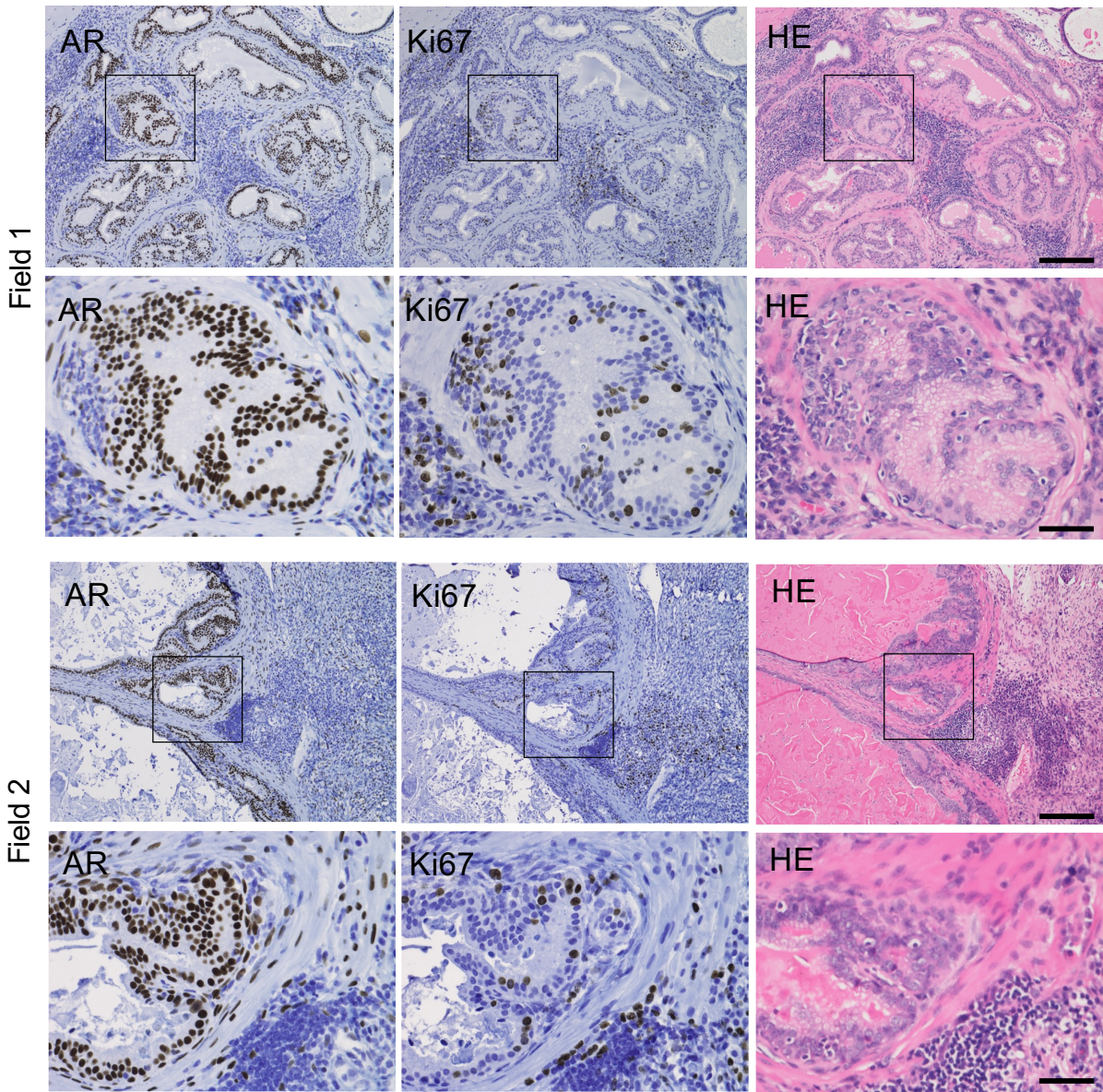

Fig. S5. Effect of WTC dust injection on prostate histology and epithelial proliferation. **A**, whole prostate scan showing widespread stromal and immune cell expansion. **B**, Low and high magnification fields showing AR positive prostate acini with increased Ki67 expression (lower mag bar = 250 μ M, higher mag bar 100 μ M).