Vaccine-Associated Measles Encephalitis in Immunocompromised Child, California, USA

Appendix

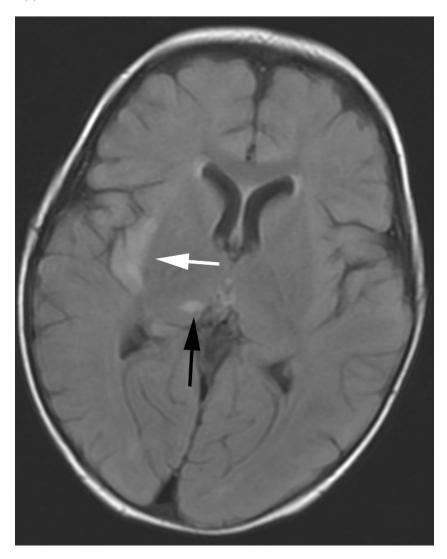

Appendix Figure 1. Axial fluid-attenuated inversion recovery (FLAIR) image at the level of the thalamus showing multifocal hyperintensities in the right insular subcortical white matter and cortex (white arrow) and right thalamus (black arrow).

