## Atezolizumab Treatment for Progressive Multifocal Leukoencephalopathy

## **Appendix**

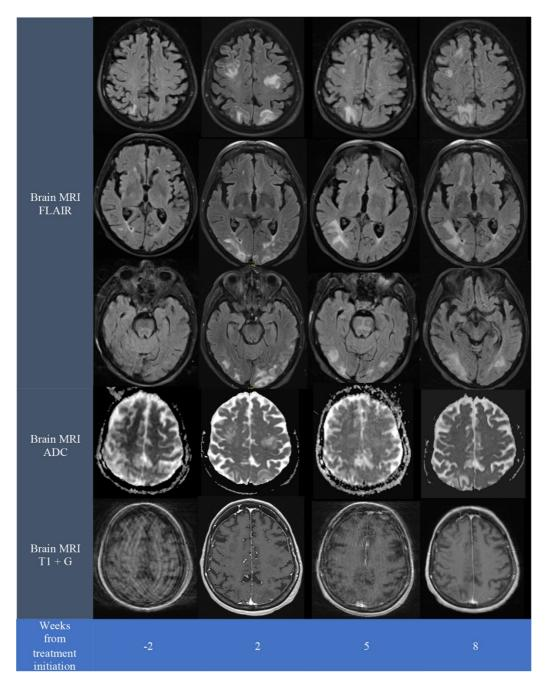

**Appendix Figure 1.** Evolution of brain MRI scans of a 77-year-old woman undergoing atezolizumab therapy for progressive multifocal leukoencephalopathy. ADC, apparent diffusion coefficient; FLAIR, fluid attenuated inversion recovery; MRI, magnetic resonance imaging; T1 + G, T1 after gadolinium injection.

